Figure 1

A. Corrugator



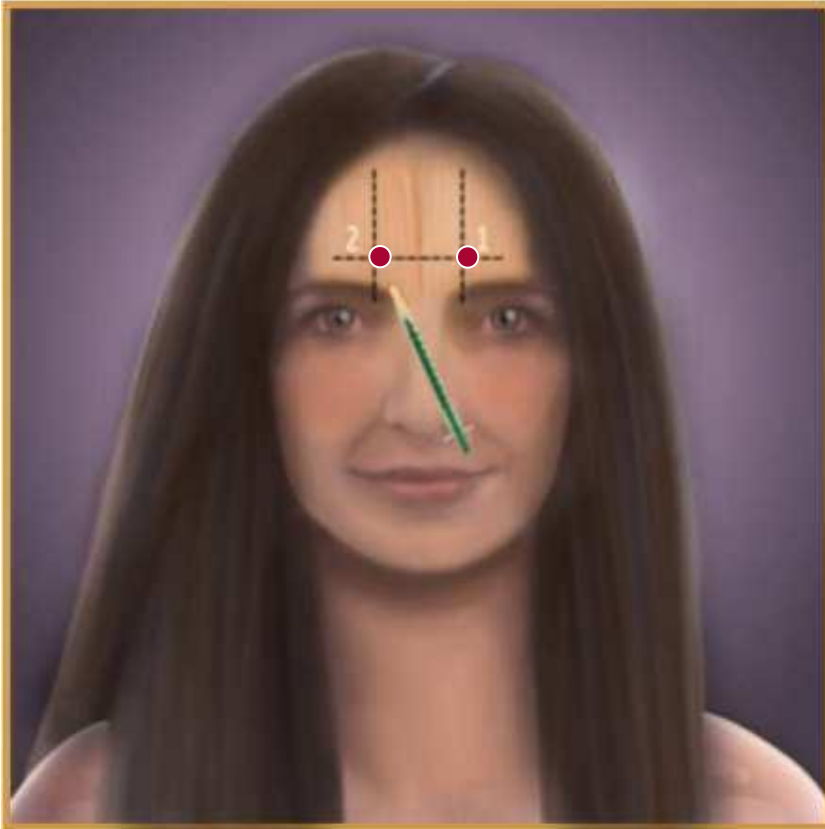

B. Procerus

Figure 2

## Frontalis

Figure 3

A. Temporalis



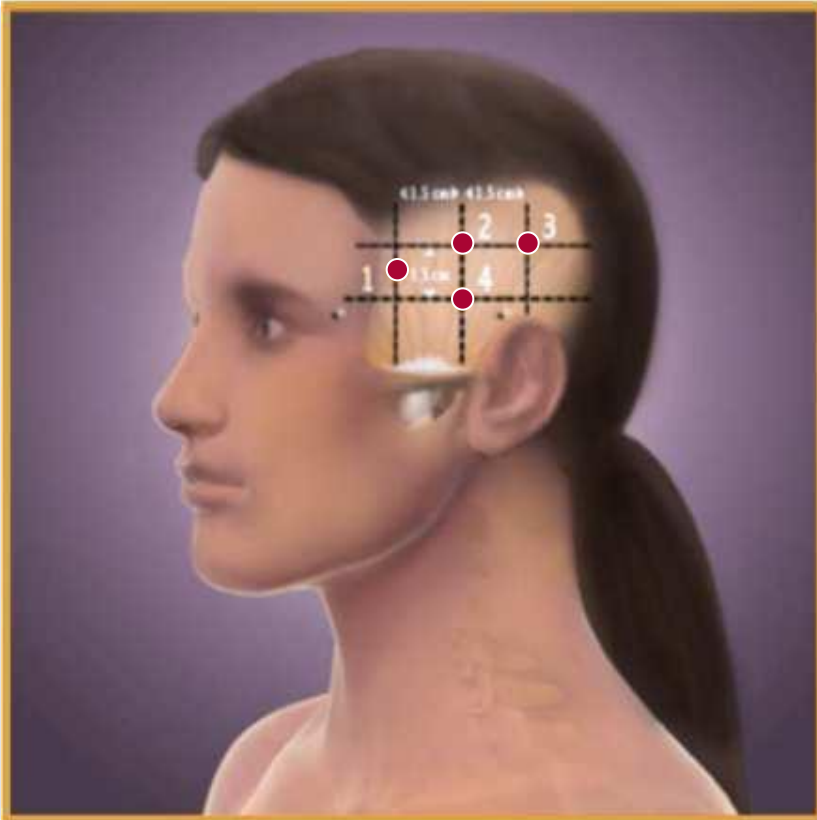

B. Occipitalis

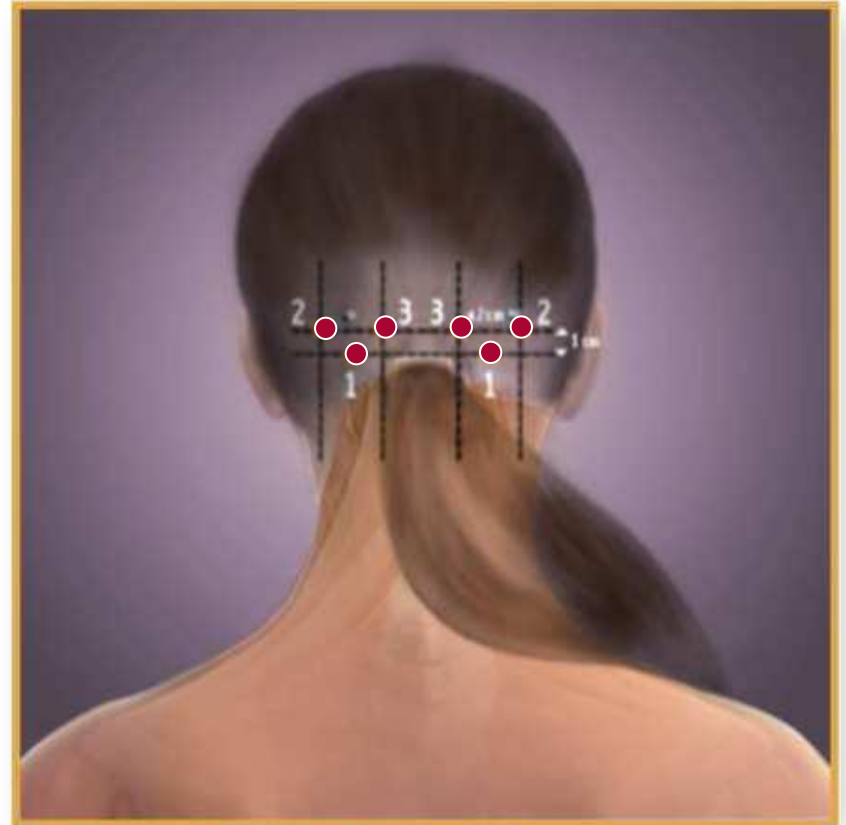

Figure 4

A. Cervical Paraspinal



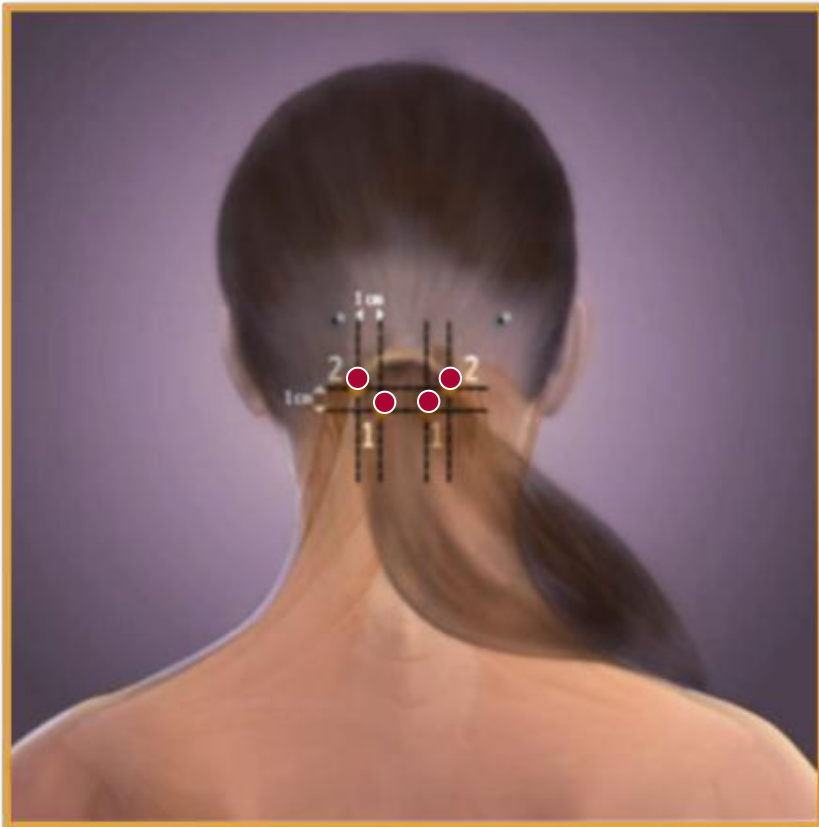

B. Trapezius

