

5-28-2021

Aggressive Herpes Zoster in Young Patients With Multiple Sclerosis Under Dimethyl Fumarate: Significance of CD8

Maria Anagnostouli
National and Kapodistrian University of Athens

Georgios Velonakis
National and Kapodistrian University of Athens

Marinos Dalakas
Thomas Jefferson University

Follow this and additional works at: <https://jdc.jefferson.edu/neurologyfp>

 Part of the [Neurology Commons](#)

[Let us know how access to this document benefits you](#)

Recommended Citation

Anagnostouli, Maria; Velonakis, Georgios; and Dalakas, Marinos, "Aggressive Herpes Zoster in Young Patients With Multiple Sclerosis Under Dimethyl Fumarate: Significance of CD8" (2021). *Department of Neurology Faculty Papers*. Paper 247.
<https://jdc.jefferson.edu/neurologyfp/247>

This Article is brought to you for free and open access by the Jefferson Digital Commons. The Jefferson Digital Commons is a service of Thomas Jefferson University's [Center for Teaching and Learning \(CTL\)](#). The Commons is a showcase for Jefferson books and journals, peer-reviewed scholarly publications, unique historical collections from the University archives, and teaching tools. The Jefferson Digital Commons allows researchers and interested readers anywhere in the world to learn about and keep up to date with Jefferson scholarship. This article has been accepted for inclusion in Department of Neurology Faculty Papers by an authorized administrator of the Jefferson Digital Commons. For more information, please contact: JeffersonDigitalCommons@jefferson.edu.

Aggressive Herpes Zoster in Young Patients With Multiple Sclerosis Under Dimethyl Fumarate

Significance of CD8⁺ and Natural Killer Cells

Maria C. Anagnostouli, MD, Georgios Velonakis, MD, and Marinos C. Dalakas, MD, FAAN

Neurol Neuroimmunol Neuroinflamm 2021;8:e1017. doi:10.1212/NXI.0000000000001017

Correspondence

Prof. Anagnostouli
managnost@med.uoa.gr

Dimethyl fumarate (DMF), approved for relapsing-remitting multiple sclerosis (RRMS), exerts immune-mediated mechanisms crucial for T-cell survival and migration, preferentially reducing CD8⁺ T cells.¹ Although baseline absolute lymphocyte count (ALC) is considered the most critical predictor of developing lymphopenia,² it was recently concluded that lymphocyte subset monitoring is not required for safety vigilance because T-cell subset reduction does not increase risks for serious infections.³

We present 2 young patients with RRMS, under DMF treatment, negative for HIV and SARS-CoV-2 (by RT-PCR in nasal swab) and with normal follow-up white blood cell (WBC)/ALC counts, who developed severe herpes zoster (HZ) infection with normal ALC but low CD8⁺ and high CD56^{bright} natural killer (NK) cells, and discuss the potential significance of T-cell immunophenotyping in HZ manifestation.

Patient 1

A 23-year-old woman was seen at age 16 years with acute cerebellar ataxia and trigeminal neuralgia. MRI showed nonenhancing T2-hyperintense periventricular and subtentorial lesions and CSF oligoclonal bands. Anti-AQP4 and anti-MOG antibodies were negative. After 6 months, new T2-hyperintense, enhancing, periventricular lesions developed and was started on interferon beta-1a with excellent response. Because of new enhancing cervical and thoracic demyelinating MRI lesions, she was started on DMF 240 mg BID 2 years ago. In March, during the first peak of COVID-19, she presented with an aggressive, blistering rash extending from the right side of back to the chest (figure), typical of HZ with positive anti-varicella-zoster virus (VZV) antibodies. She reported chickenpox in childhood. DMF was discontinued, and 1-week treatment with brivudine (bromovinyldeoxyuridine) began followed by valaciclovir 1,000 mg TID for 20 days, tapered to 500 mg daily. Her WBC and ALC counts were normal but had low CD3⁺, very low CD8⁺, low-normal CD4⁺ T cells, and very high NK cells (table). After 2 months, the rash improved. Repeated MRI of the brain and cervical spine was stable. She was started on glatiramer acetate 40 mg 3 times/wk. After 3 months, CD3⁺, CD4⁺, and CD8⁺ T subsets remain still low (table). Although SARS-CoV-2-PCR was negative and always asymptomatic, she had antibodies to SARS-CoV-2-spike protein when tested 10 months after the HZ manifestation.

Patient 2

A 42-year-old man was admitted at age 28 years, with acute right arm numbness and dysuria. He had 2 other acute episodes 2 years earlier. MRI revealed multiple T2-hyperintense

From the Multiple Sclerosis and Demyelinating Diseases Unit and Immunogenetics Laboratory (M.C.A.), 1st Department of Neurology, Medical School, National and Kapodistrian University of Athens, NKUA, Aeginition University Hospital, Athens, Greece; Research Unit of Radiology (G.V.), 2nd Department of Radiology, Medical School, National and Kapodistrian University of Athens, Greece; Neuroimmunology Unit (M.C.D.), Department of Pathophysiology, National and Kapodistrian University of Athens, Greece; and Department of Neurology (M.C.D.), Thomas Jefferson University, Philadelphia, PA.

Go to [Neurology.org/NN](https://www.neurology.org/NN) for full disclosures. Funding information is provided at the end of the article.

The Article Processing Charge was funded by the authors.

This is an open access article distributed under the terms of the Creative Commons Attribution-NonCommercial-NoDerivatives License 4.0 (CC BY-NC-ND), which permits downloading and sharing the work provided it is properly cited. The work cannot be changed in any way or used commercially without permission from the journal.

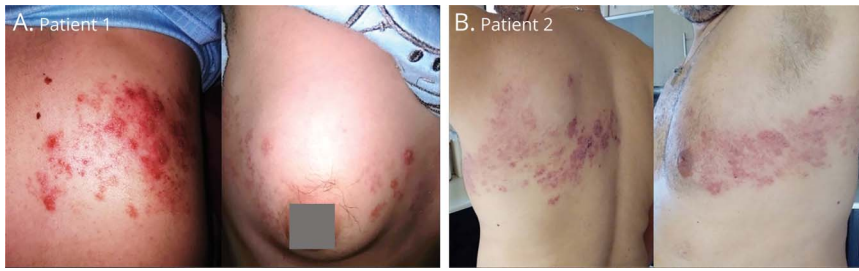

Extensive, blistering, herpes zoster (HZ) rash extending from the right back to the anterior chest in (A) patient 1 and from the left back to the anterior chest in (B) patient 2.

periventricular, subcortical, and cervical lesions. He was given glatiramer acetate but because of 2 subsequent relapses was started on DMF 240 mg BID 2 years ago. In October, during the COVID-19 peak, he developed an aggressive blistering rash, extending from his left back to the chest, typical of HZ with positive anti-VZV antibodies (figure). DMF was discontinued and was treated with 2-week brivudine followed by valaciclovir 1,000 mg TID for 30 days, tapered to 500 mg daily. WBC and ALC were slightly below normal (grade-1 lymphocytopenia), but immunophenotyping showed low CD3, very low CD8⁺, and very high NK cells with increased CD4⁺ and CD19⁺ T cells (table). After 1 month, the rash improved, but his CD3⁺ and CD8-T cells remain low and NK cells high (table). MRI showed a new enhancing demyelinating cervical lesion, treated with corticosteroids. He was SARS-CoV-2-antibody-negative.

Discussion

VZV is a lymphotropic virus, which in immunosuppressed patients can be reactivated leading to HZ infection. Our patients are probably the first young, not immunodeficient patients with normal ALC to manifest severe HZ while on DMF, without any new CNS-clinical signs to warrant CSF examination. The study of their T-cell immunophenotyping at onset and after the

infection revealed low CD8⁺ T cells and increased CD56^{bright} NK cells that may be implicated in extensive HZ manifestation.

VZV acts on immune cells through cell-surface proteins, like programmed cell death protein 1 (PD-1), eliciting an immunoinhibitory function and reducing T-cell activation and cytokine secretion. DMF causes reduction of CD8⁺ T-cells, and CD8-cell depletion is associated with increased VZV reactivation,^{4,5} but whether in both our patients, the noted CD8⁺ T-cell reduction was the only culprit is unclear.

DMF also upregulates CD56^{bright} NK cells, which, in turn, inhibits CD4⁺ and CD8⁺ IFN γ -producing T-cell populations, promoting an anti-inflammatory state and enhancing its beneficial effects in DMF-treated patients.⁶ VZV can however cause a productive infection of human CD56^{bright} NK cells and upregulates surface expression of chemokine receptors associated with trafficking to the skin where highly infectious lesions develop.⁷ The high number of CD56^{bright} NK cells noted in both our patients at the onset of skin rash might have facilitated the spread of VZV to the skin, producing such aggressive lesions unusual for young nonimmunosuppressed patients, requiring 6 weeks of antiviral therapy before resolution of skin lesions began. It is likely that the low CD8⁺ cells triggered HZ reactivation, but the presence of increased NK

Table Lymphocyte Immunophenotyping at the Time of HZ Onset and at Follow-up Periods, 3 Months Later for Patient 1 and 1 Month for Patient 2

		WBC	ALC	CD3 ⁺	CD3 ⁺ CD4 ⁺	CD3 ⁺ CD8 ⁺	CD19 ⁺	NK
Patient 1	Onset of HZ	5,600	1,800	56.0%; 1,000*	41.9%; 734	13.1%; 230*	12.9%; 235	28.7%; 523*
	After 3 mo	4,500	1,700	61.1%; 944*	45.6%; 664	13.8%; 201 *	10.4%; 170	26.3%; 428*
	Normal range laboratory 1	>4,000	>1,000	69%–81%; >1,500	40%–55%	22%–30%; >342	7%–18%	6%–15%; <350
Patient 2	Onset of HZ	3,160*	929*	41.4%; 385*	75.5%; 290*	18.3%; 70*	22.2%; 206*	33.8%; 314*
	After 1 mo	7,460	1,634	46.4%; 758*	73%; 553*	22.6%; 171*	30%; 490*	22.1%; 361*
	Normal range laboratory 2	>3,700	>1,000	75%–85%; >1,000	53%–65%	24–41; >250	3%–18%	<18%; <180

Abbreviations: ALC = absolute lymphocyte count; HZ = herpes zoster, >lower limit of normal, <upper limit of normal; WBC = white blood cell. The low CD3⁺CD8⁺ cells and high NK cells are marked with an asterisk, providing the % and the total cell counts. The immunophenotyping was performed in 2 different laboratories (patient 1, laboratory 1; patient 2, laboratory 2), with different normal range; the cell percentage (%) is therefore representative.

cells facilitated such an extensive manifestation. Our cases highlight that T-cell subset monitoring may still have a role during DMF therapy and that the combination of low CD8/high NK requires attention. Although rare, the cases raise the question of pharmacovigilance and consideration for VZV vaccination in certain DMF-receiving patients.

Study Funding

The authors report no targeted funding.

Disclosure

The authors report no disclosures relevant to the manuscript. Go to [Neurology.org/NN](https://www.neurology.org/NN) for full disclosures.

Publication History

Received by *Neurology: Neuroimmunology & Neuroinflammation* January 2, 2021. Accepted in final form March 22, 2021.

Appendix Authors

Name	Location	Contribution
Maria C. Anagnostouli, MD	National and Kapodistrian University of Athens, Athens, Greece	Design or conceptualization of the study, major role in the acquisition of data, analysis or interpretation of the data, and drafting or revising the article for intellectual content

Appendix (continued)

Name	Location	Contribution
Georgios Velonakis, MD	National and Kapodistrian University of Athens, Greece	Major role in the acquisition of data and drafting or revising the article for intellectual content
Marinos C. Dalakas, MD, FAAN	National and Kapodistrian University of Athens, Greece; Thomas Jefferson University, Philadelphia, PA	Major role in the acquisition of data, analysis or interpretation of the data, and drafting or revising the article for intellectual content

References

- Spencer MC, Crabtree-Hartman EC, Lehmann-Horn K, Cree B, Zamvil SS. Reduction of CD8+ T lymphocytes in multiple sclerosis patients treated with dimethyl fumarate. *Neurol Neuroimmunol Neuroinflamm*. 2015;2(3):e76.
- de la Maza SS, Medina S, Villarrubia N, et al. Factors associated with dimethyl fumarate-induced lymphopenia. *J Neurol Sci*. 2019;398:4-8.
- Mehta D, Miller C, Arnold DL, et al. Effect of dimethyl fumarate on lymphocytes in RRMS: implications for clinical practice. *Neurology*. 2019;92(15):e1724-e1738.
- Jones D, Como CN, Jing L, et al. Varicella zoster virus productively infects human peripheral blood mononuclear cells to modulate expression of immunoinhibitory proteins and blocking PD-L1 enhances virus specific CD8+ T cell effector function. *PLoS Pathog*. 2019;15(3):e1007650.
- Weinberg A, Levin MJ. VZV T cell-mediated immunity. *Curr Top Microbiol Immunol*. 2010;342:341-357.
- Al-Ani M, Elemam NM, Hundt JE, Maghazachi AA. Drugs for multiple sclerosis activate natural killer cells: do they protect against COVID-19 infection? *Infect Drug Resist*. 2020;13:3243-3254.
- Campbell TM, McSharry BP, Steain M, Ashhurst TM, Slobedman B, Abendroth A. Varicella zoster virus productively infects human natural killer cells and manipulates phenotype. *PLoS Pathog*. 2018;14(4):e1006999.

Neurology[®] Neuroimmunology & Neuroinflammation

Aggressive Herpes Zoster in Young Patients With Multiple Sclerosis Under Dimethyl Fumarate: Significance of CD8+ and Natural Killer Cells

Maria C. Anagnostouli, Georgios Velonakis and Marinos C. Dalakas

Neurol Neuroimmunol Neuroinflamm 2021;8;

DOI 10.1212/NXI.0000000000001017

This information is current as of May 28, 2021

Updated Information & Services	including high resolution figures, can be found at: http://nn.neurology.org/content/8/4/e1017.full.html
References	This article cites 7 articles, 1 of which you can access for free at: http://nn.neurology.org/content/8/4/e1017.full.html##ref-list-1
Subspecialty Collections	This article, along with others on similar topics, appears in the following collection(s): Multiple sclerosis http://nn.neurology.org/cgi/collection/multiple_sclerosis
Permissions & Licensing	Information about reproducing this article in parts (figures, tables) or in its entirety can be found online at: http://nn.neurology.org/misc/about.xhtml#permissions
Reprints	Information about ordering reprints can be found online: http://nn.neurology.org/misc/addir.xhtml#reprintsus

Neurol Neuroimmunol Neuroinflamm is an official journal of the American Academy of Neurology. Published since April 2014, it is an open-access, online-only, continuous publication journal. Copyright Copyright © 2021 The Author(s). Published by Wolters Kluwer Health, Inc. on behalf of the American Academy of Neurology. All rights reserved. Online ISSN: 2332-7812.

