

9-1-2021

Neutrophil-rich, noncollagenous 16A domain-negative bullous pemphigoid associated with psoriasis

Morgan E Sussman

Lewis Katz School of Medicine at Temple University

Shoshana K Grossman

Lewis Katz School of Medicine at Temple University

Sylvia Hsu

Lewis Katz School of Medicine at Temple University

Jason B. Lee

Thomas Jefferson University

Kiran Motaparathi

University of Florida School of Medicine

Follow this and additional works at: <https://jdc.jefferson.edu/dcbfp>

 Part of the [Dermatology Commons](#)

[Let us know how access to this document benefits you](#)

Recommended Citation

Sussman, Morgan E; Grossman, Shoshana K; Hsu, Sylvia; Lee, Jason B.; and Motaparathi, Kiran, "Neutrophil-rich, noncollagenous 16A domain-negative bullous pemphigoid associated with psoriasis" (2021). *Department of Dermatology and Cutaneous Biology Faculty Papers*. Paper 160.
<https://jdc.jefferson.edu/dcbfp/160>

This Article is brought to you for free and open access by the Jefferson Digital Commons. The Jefferson Digital Commons is a service of Thomas Jefferson University's [Center for Teaching and Learning \(CTL\)](#). The Commons is a showcase for Jefferson books and journals, peer-reviewed scholarly publications, unique historical collections from the University archives, and teaching tools. The Jefferson Digital Commons allows researchers and interested readers anywhere in the world to learn about and keep up to date with Jefferson scholarship. This article has been accepted for inclusion in Department of Dermatology and Cutaneous Biology Faculty Papers by an authorized administrator of the Jefferson Digital Commons. For more information, please contact: JeffersonDigitalCommons@jefferson.edu.

Neutrophil-rich, noncollagenous 16A domain-negative bullous pemphigoid associated with psoriasis



Morgan E. Sussman, BS, BA,^a Shoshana K. Grossman, MD,^a Sylvia Hsu, MD,^a Jason B. Lee, MD,^b and Kiran Motaparthy, MD^c
Philadelphia, Pennsylvania and Gainesville, Florida

Key words: bullous pemphigoid; NC16A domain; neutrophils; psoriasis.

INTRODUCTION

Bullous pemphigoid (BP) is the most common autoimmune bullous disease.¹ The association between BP and psoriasis has been frequently reported.² The most common histopathologic and serologic findings in patients with BP include a subepidermal blister with eosinophils^{3,4} and BP180-noncollagenous 16A (NC16A) reactivity, demonstrated using enzyme-linked immunosorbent assay (ELISA).¹ Uncommonly, the histopathology of BP may be rich in neutrophils. Additionally, epitope spreading, which leads to the diversification of autoantigen targeting, has a role in the production of non-NC16A autoantibodies in patients with BP.⁵ Herein, we present a case of BP associated with psoriasis that demonstrated neutrophilic infiltrates and NC16A domain nonreactivity.

CASE REPORT

A 63-year-old woman with an 8-month history of untreated, predominantly inverse psoriasis consisting of erythematous, scaly plaques of the inframammary folds, extensor surfaces, and groin presented with new pruritic blisters on the arms, legs, and trunk (Figs 1 and 2). Mucosal lesions were absent. Based on the clinical features and distribution of the lesions, a clinical diagnosis of coexisting inverse psoriasis and BP was made. Biopsies were performed for routine histopathology and direct immunofluorescence (DIF).

The histopathology of a plaque obtained from the inframammary fold was diagnostic for psoriasis

Abbreviations used:

BP:	bullous pemphigoid
ELISA:	enzyme-linked immunosorbent assay
Ig:	immunoglobulin
NC16A:	noncollagenous 16A
DIF:	direct immunofluorescence

(Fig 3). The histopathology of a bulla obtained from the upper portion of the arm demonstrated a neutrophil-rich subepidermal bulla, for which the histopathologic differential diagnosis included bullous systemic lupus erythematosus, linear immunoglobulin (Ig) A bullous dermatosis, dermatitis herpetiformis, anti-p200 (anti-laminin gamma 1) pemphigoid, and neutrophil-rich forms of BP and epidermolysis bullosa acquisita (Fig 4). The result of DIF performed on the biopsy material obtained from the right thigh was initially negative. However, repeat DIF performed on another sample obtained from the left thigh demonstrated strong linear deposition of IgG and C3 at the dermoepidermal junction, consistent with pemphigoid. Indirect immunofluorescence with the IgG class using the salt-split skin technique demonstrated immunofluorescence at the basement membrane zone in an epidermal pattern. The titer of antinuclear antibody was only 1:80 in a speckled pattern, and the patient lacked clinical findings of systemic lupus erythematosus. Additionally, the result of ELISA for autoantibodies against type VII collagen was negative. Taken together with the results of indirect immunofluorescence, the diagnoses of

From the Department of Dermatology, Lewis Katz School of Medicine at Temple University,^a and Department of Dermatology and Cutaneous Biology, Thomas Jefferson University, Philadelphia^b; and Department of Dermatology, University of Florida School of Medicine, Gainesville.^c

Funding sources: None.

IRB approval status: Not applicable.

Correspondence to: Sylvia Hsu, MD, Department of Dermatology, Lewis Katz School of Medicine at Temple University, 3401 N.

Broad Street, Outpatient Building, 5th Floor, Philadelphia, PA 19140. E-mail: Sylvia.Hsu@tuhs.temple.edu.

JAAD Case Reports 2021;16:137-40.

2352-5126

© 2021 by the American Academy of Dermatology, Inc. Published by Elsevier, Inc. This is an open access article under the CC BY license (<http://creativecommons.org/licenses/by/4.0/>).

<https://doi.org/10.1016/j.jidcr.2021.08.025>



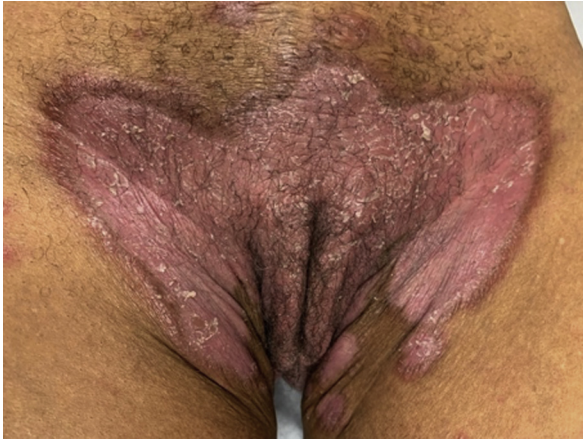

Fig 1. The image shows psoriasis in the patient, with scaly, erythematous plaque in the suprapubic area.



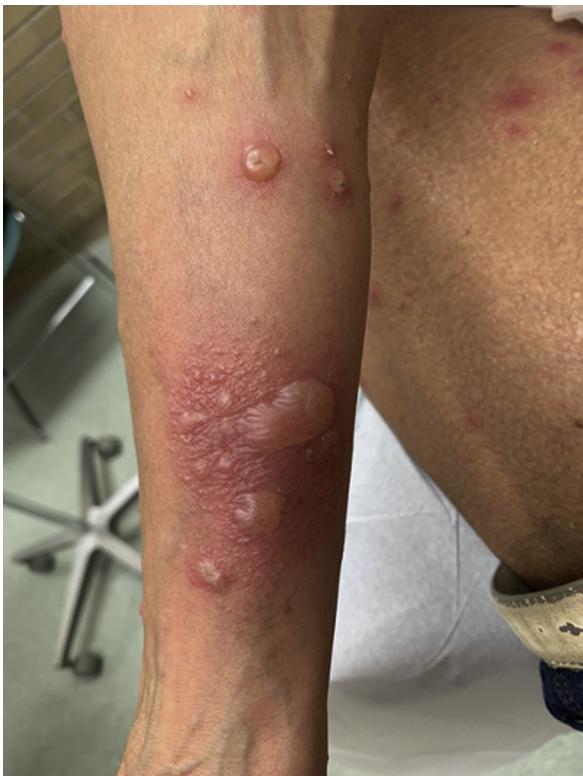

Fig 2. The image shows bullous pemphigoid. Tense bullae can be seen, with surrounding erythema on the upper portion of the right arm.

epidermolysis bullosa acquisita and bullous systemic lupus erythematosus were less likely. The results of initial and repeat ELISAs for circulating autoantibodies directed against BP180 and BP230 were negative.

Upon initiation of prednisone at 60 mg daily, the patient experienced rapid clinical improvement in both psoriasis and BP. Upon tapering of prednisone, the patient's psoriasis began to flare. At this time, adalimumab was added to the treatment regimen;

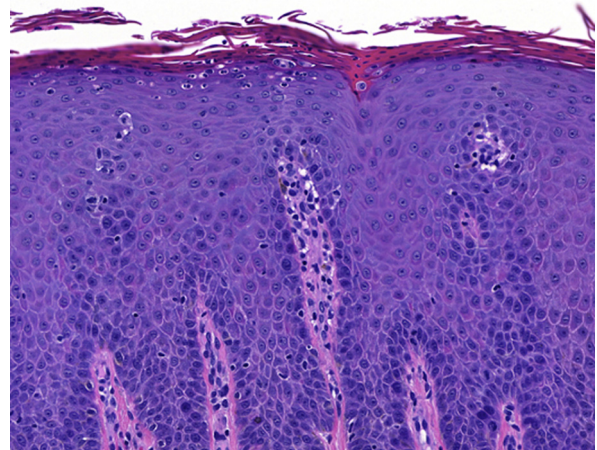

Fig 3. The image shows psoriasis histopathology. Left inframammary fold biopsy: psoriasiform hyperplasia, parakeratosis, absent granular layer, and intracorneal and intraepidermal neutrophils (hematoxylin-eosin stain; original magnification: $\times 100$.)

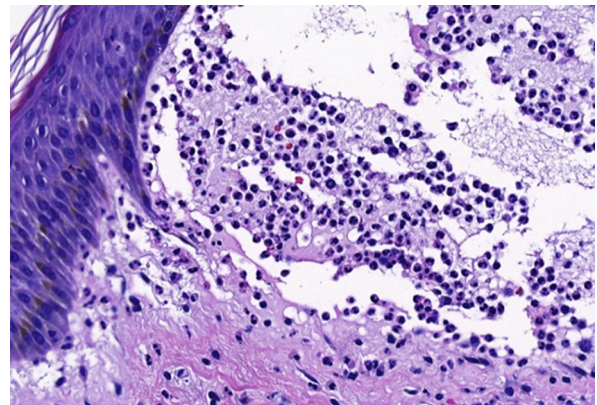

Fig 4. The image shows bullous pemphigoid histopathology. Biopsy of the upper portion of the right arm: subepidermal blister with neutrophils (hematoxylin-eosin stain; original magnification: $\times 100$.)

thereafter, the patient's BP remained under control during the tapering of prednisone.

DISCUSSION

The decision to repeat DIF was driven by the clinical morphology that was strongly suggestive of BP in association with psoriasis (psoriasis pemphigoides) and by the risk of a false-negative DIF result in 33% of biopsies performed on the lower extremity, although a more recent study demonstrated that the risk of a false-negative DIF result in patients with BP does not vary by anatomic site.⁶ Additionally, a lower DIF positivity rate in patients with comorbid BP and psoriasis than in those with BP alone has been reported.⁷ Patients with psoriasis alone may have a

positive DIF result, but this is limited to granular deposition of C5b-9.⁴ Thus, the second DIF in this case, which revealed the linear deposition of IgG and C3, reflected a true-positive result for BP because this pattern is not seen in patients with psoriasis alone.⁴ In this case, the repeat DIF yielded a positive result, whereas ELISA yielded persistently negative results for BP180 and BP230 IgG reactivity. DIF is the gold standard diagnostic test for BP, with a sensitivity of 91%.⁸ In contrast, the sensitivities of BP180 and BP230 ELISAs are 89% and 59%, respectively.^{8,9}

The current literature estimates that about 8%-10% of patients with BP have a negative ELISA result.¹ This result, however, represents a false-negative result due to the limitations of traditional ELISA testing. Traditional ELISA is used to detect autoantibodies that bind to a specific region of the BP180 structural protein, referred to as the NC16A domain.¹ In a study by Fairley et al,¹ up to 7.8% of patients with BP were seronegative for BP180, as determined using ELISA. Additionally, the authors located 4 extracellular antigenic regions outside of the classic NC16A domain. Patients with NC16A domain-negative BP cannot be identified using traditional ELISA.

Epitope spreading is defined as the expansion of immune response to the same antigen, occurring as a result of tissue inflammation or physical proximity.⁵ Epitope spreading occurs within the BP180 protein, leading to the diversification of immune response.⁵ Early in NC16A domain-negative BP, autoantibodies initially target the immunodominant NC16A domain. Chronic tissue damage then leads to the exposure and recognition of secondary epitopes.⁵ One hypothesis speculates that psoriasis triggers persistent inflammation at the dermoepidermal junction.² It is possible that this chronic inflammation facilitates epitope spreading in patients with NC16A domain-negative BP.

The association between psoriasis and BP has been described in several studies,² and BP is 3.05 times more likely to develop in psoriatic patients than in matched controls. Notably, psoriasis preceded the development of BP in all patients in a case-control study.¹⁰ Additional reports of NC16A domain-negative BP and concurrent psoriasis have been documented in the literature.^{1,7} Among a series of patients with BP and comorbid psoriasis, over 25% were seronegative for BP180 NC16A, as determined using ELISA.⁷

Although BP is traditionally associated with an eosinophilic infiltrate,^{3,4} neutrophil-rich BP has been rarely described.^{3,11} According to a retrospective review, neutrophils comprised a significant portion of inflammatory infiltrates in 16% of patients.¹²

Neutrophilic predominance has been reported in cases of drug-induced BP,¹³ specifically in association with immune checkpoint inhibitor therapy.¹³ A recent report described neutrophil-rich BP in association with psoriasis.³ The authors hypothesized that interleukin 17A, a strong neutrophil chemoattractant that also plays a major role in psoriasis pathogenesis, induces the formation of neutrophil-predominant blisters.³

Corticosteroid administration in patients with psoriasis is often avoided because of the potential risk of flares following steroid withdrawal. However, flares of psoriasis occur in less than 2% of patients during or immediately after treatment with systemic corticosteroids.¹⁴ Although the patient presented here experienced flares following corticosteroid taper, greater evidence supports the use of systemic steroids in patients with BP and psoriasis. Methotrexate or interleukin 17 inhibitors, both of which are effective in both the conditions, can be used concurrently with or after systemic steroids.^{15,16}

Conflicts of interest

None disclosed.

REFERENCES

1. Fairley JA, Bream M, Fullenkamp C, Syrbu S, Chen M, Messingham KN. Missing the target: characterization of bullous pemphigoid patients who are negative using the BP180 enzyme-linked immunosorbent assay. *J Am Acad Dermatol*. 2013;68(3):395-403. <https://doi.org/10.1016/j.jaad.2012.09.012>
2. Dainichi T, Kabashima K. Interaction of psoriasis and bullous diseases. *Front Med (Lausanne)*. 2018;5:222. <https://doi.org/10.3389/fmed.2018.00222>
3. Inamura E, Tsujiwaki M, Ujiie H, et al. Bullous pemphigoid associated with psoriasis showing marked neutrophilic infiltrates. *J Dtsch Dermatol Ges*. 2021;19(1):105-108. <https://doi.org/10.1111/ddg.14166>
4. Anand S, Gupta P, Bhardwaj R, et al. Is psoriasis an autoimmune disease? Interpretations from an immunofluorescence-based study. *J Cutan Pathol*. 2017;44(4):346-351. <https://doi.org/10.1111/cup.12891>
5. Didona D, Di Zenzo G. Humoral epitope spreading in autoimmune bullous diseases. *Front Immunol*. 2018;9:779. <https://doi.org/10.3389/fimmu.2018.00779>
6. Perry DM, Wilson A, Self S, Maize JC. False-negative rate of direct immunofluorescence on lower extremities in bullous pemphigoid. *Am J Dermatopathol*. 2021;43(1):42-44. <https://doi.org/10.1097/DAD.0000000000001710>
7. Ständer S, Schmidt E, Zillikens D, Thaçi D, Ludwig RJ, Kridin K. Patients with bullous pemphigoid and comorbid psoriasis present with less blisters and lower serum levels of anti-BP180 autoantibodies. *J Eur Acad Dermatol Venereol*. 2020;35(4):981-987. <https://doi.org/10.1111/jdv.17013>
8. Sárdy M, Kostaki D, Varga R, Peris K, Ruzicka T. Comparative study of direct and indirect immunofluorescence and of bullous pemphigoid 180 and 230 enzyme-linked immunosorbent assays for diagnosis of bullous pemphigoid. *J Am Acad Dermatol*. 2013;69(5):748-753. <https://doi.org/10.1016/j.jaad.2013.07.009>

9. Sitaru C, Dähnrich C, Probst C, et al. Enzyme-linked immunosorbent assay using multimers of the 16th non-collagenous domain of the BP180 antigen for sensitive and specific detection of pemphigoid autoantibodies. *Exp Dermatol*. 2007;16(9):770-777. <https://doi.org/10.1111/j.1600-0625.2007.00592>
10. Kridin K, Bergman R. Association between bullous pemphigoid and psoriasis: a case-control study. *J Am Acad Dermatol*. 2017; 77(2):370-372. <https://doi.org/10.1016/j.jaad.2017.02.057>
11. Farmer ER. Subepidermal bullous diseases. *J Cutan Pathol*. 1985;12(3-4):316-321. <https://doi.org/10.1111/j.1600-0560.1985.tb01635>
12. BinJadeed HF, Alyousef AM, Alsaif FM, Alhumidi AA, Alotaibi HO. Histologic characterization of cellular infiltration in autoimmune subepidermal bullous diseases in a tertiary hospital in Saudi Arabia. *Clin Cosmet Investig Dermatol*. 2018; 11:187-194 <https://doi.org/10.2147/CCID.S158388>
13. Morris LM, Lewis HA, Cornelius LA, Chen DY, Rosman IS. Neutrophil-predominant bullous pemphigoid induced by checkpoint inhibitors: a case series. *J Cutan Pathol*. 2020; 47(8):742-746. <https://doi.org/10.1111/cup.13687>
14. Gregoire AR, DeRuyter BK, Stratman EJ. Psoriasis flares following systemic glucocorticoid exposure in patients with a history of psoriasis. *JAMA Dermatol*. 2020;157(2):198-201. <https://doi.org/10.1001/jamadermatol.2020.4219>
15. Kamata M, Asano Y, Shida R, et al. Secukinumab decreased circulating anti-BP180-NC16A autoantibodies in a patient with coexisting psoriasis vulgaris and bullous pemphigoid. *J Dermatol*. 2019;46(6):e216-e217. <https://doi.org/10.1111/1346-8138.14760>
16. Delaunerie S, Assikar S, Prudhomme R, et al. Methotrexate is safe and efficient as long-term treatment for bullous pemphigoid. *Eur J Dermatol*. 2019;29(2):217-218. <https://doi.org/10.1684/ejd.2019.3501>