

---

February 2008

# Rosai-Dorfman disease of the colon

Rahul A. Nathwani  
*Thomas Jefferson University*

Lawrence Kenyon  
*Thomas Jefferson University*

Thomas E. Kowalski  
*Thomas Jefferson University, thomas.kowalski@jefferson.edu*

## Let us know how access to this document benefits you

Follow this and additional works at: <http://jdc.jefferson.edu/medfp>

 Part of the [Medical Genetics Commons](#)

---

### Recommended Citation

Nathwani, Rahul A.; Kenyon, Lawrence; and Kowalski, Thomas E., "Rosai-Dorfman disease of the colon" (2008). *Department of Medicine Faculty Papers*. Paper 28.

<http://jdc.jefferson.edu/medfp/28>

This Article is brought to you for free and open access by the Jefferson Digital Commons. The Jefferson Digital Commons is a service of Thomas Jefferson University's [Center for Teaching and Learning \(CTL\)](#). The Commons is a showcase for Jefferson books and journals, peer-reviewed scholarly publications, unique historical collections from the University archives, and teaching tools. The Jefferson Digital Commons allows researchers and interested readers anywhere in the world to learn about and keep up to date with Jefferson scholarship. This article has been accepted for inclusion in Department of Medicine Faculty Papers by an authorized administrator of the Jefferson Digital Commons. For more information, please contact: [JeffersonDigitalCommons@jefferson.edu](mailto:JeffersonDigitalCommons@jefferson.edu).

## Rosai-Dorfman Disease of the Colon

Rahul A. Nathwani, MD, Lawrence Kenyon, MD, PhD, and Thomas Kowalski, MD

Formatted: Font: Not Bold

Rosai-Dorfman disease (RDD), formerly referred to as sinus histiocytosis with massive lymphadenopathy, was first described by Rosai and Dorfman in 1969 (1). Initially thought to be a disease limited to lymph nodes, RDD is now recognized to involve a variety of organs. Although gastrointestinal involvement has been reported, it remains rare. To our knowledge, there have been no cases of RDD reported in the gastroenterology literature and no cases evaluated with endoscopic ultrasound.

### Case Report

A 50 year old African American female was found to have hemocult positive stool and anemia. The patient described intermittent hematochezia for 6 months but reported no other gastrointestinal or systemic symptoms. Colonoscopy revealed numerous firm focally pigmented extramucosal nodules 5-25 cm from the anal verge (Figure A) with the remainder of the colon appearing normal. Endoscopic

Formatted: Font: 9 pt

Formatted: Space Before: 0 pt, After: 0 pt, Line spacing: single

Formatted: Font: 9 pt

This article has been peer reviewed. It is the authors' final version prior to publication in Gastrointestinal Endoscopy, published ahead of print February 19, 2008. The published version is available at <http://doi.org/10.1016/j.gie.2007.11.007>. Copyright 2008 by Elsevier, Inc.

ultrasound demonstrated well-demarcated hypoechoic submucosal masses with intact muscularis propria (Figure B) and multiple oval peri-colonic lymph nodes. (Figure C). A snare biopsy of a representative nodule was performed.

Histologically, the nodule contained a chronic mixed inflammatory cell infiltrate, bands of fibrosis and large histiocytes with abundant pale eosinophilic cytoplasm and round vesicular nuclei. The histiocytes expanded both the lamina propria and the submucosa, the latter of which was massively expanded (Figure D). The histiocytes were immunoreactive for S100, CD68 and vimentin but negative for CD1a, alpha smooth muscle actin, c-Kit, synaptophysin, chromogranin, AIK-1, NSE, neurofilament protein and CD34. Emperipolesis with engulfment of plasma cells and neutrophils was most evident with the immunohistochemical stains for S100 and CD68.

## **Discussion**

RDD is a rare histiocytic proliferative disorder of unknown etiology. Typically, it presents in children or young adults as painless cervical lymphadenopathy associated with fever, night sweats, malaise, and weight loss. There is a slight predilection for males and individuals of

African descent (2). Laboratory abnormalities may include an elevated erythrocyte sedimentation rate, anemia, neutrophilia, and polyclonal hypergammaglobulinemia. Extranodal involvement is reported to occur in 40% of the cases (2), most commonly involving bone, skin and soft tissue, central nervous system, eye and orbit, salivary glands and respiratory tract. Gastrointestinal tract involvement is rare, with a few case reports of disease involving the jejunum, appendix, colon, liver and pancreas (3). The majority of patients with gastrointestinal involvement have been asymptomatic with the disease being discovered incidentally. Lauwers (3) recognized a predilection of RDD to involve the more distal portions of the gastrointestinal tract with concomitant involvement of other nodal and/or extranodal sites.

Histologically, RDD is characterized by the presence of S100 positive and CD1a negative histiocytes, which exhibit emperipolesis or lymphocytphagocytosis, in the absence of eosinophils. The histiocytes are localized to the submucosa with occasional focal extension into the lamina propria. These features allow for distinction between RDD and Langerhans cell histiocytosis.

Although RDD is considered idiopathic, some evidence exists to suggest that immune dysfunction (4) and viral (EBV, HHV-6) infections (5, 6) play a role in its pathogenesis.

Two distinct disease patterns have been described. The more common pattern involves nodal disease from a single region and is typically self-limited with a tendency for total spontaneous regression. The second pattern, which includes disease with gastrointestinal involvement, involves several nodal or extranodal sites and usually runs a protracted course with intermittent exacerbations and remissions. Disease severity is dictated by the number and type of extranodal sites involved. Severe disease has been treated with chemotherapy and radiation therapy with variable success (7,8).

Thus far, our patient appears to have disease limited to her colon and peri-colonic lymph nodes. She remains asymptomatic and will be monitored for the development of disease related symptoms.

## References

- 1) Rosai J, Dorfman RF. Sinus histiocytosis with massive lymphadenopathy: A newly recognized benign clinicopathological entity. *Arch Pathol* 1969;87:63-70.
- 2) Foucar E, Rosai J, Dorfman RF. Sinus histiocytosis with massive lymphadenopathy (Rosai-Dorfman disease): Review of the entity. *Semin Diagn Pathol* 1990;7:19-73.
- 3) Lauwers GY, Perez-Atayde A, Dorfman RF, Rosai J. The Digestive System Manifestations of Rosai-Dorfman Disease (Sinus Histiocytosis With Massive Lymphadenopathy): Review of 11 Cases. *Hum Pathol.* 2000;31:380-385.
- 4) Maennie DL, Grierson HL, Gnarra DG, Weisenburger DD. Sinus histiocytosis with massive lymphadenopathy: A spectrum of disease associated with immune dysfunction. *Pediatr Pathol* 1991;11:399-412.
- 5) Levine PH, Jahan N, Murari P, et al. Detection of human herpesvirus 6 in tissues involved by sinus histiocytosis with massive lymphadenopathy (Rosai-Dorfman disease). *J Infect Dis* 1992;166:291-295.

- 6) Baidam EM, Ewing CI, D'Souza SW, Stevens RF. Sinus histiocytosis with massive lymphadenopathy (Rosai-Dorfman disease): Response to acyclovir. *J R Soc Med* 1992;85:179-180.
- 7) Suarez CR, Weller WP, Silberman S, et al. Sinus histiocytosis with massive lymphadenopathy: Remission with chemotherapy. *Am J Pediatr Hematol Oncol* 1983;5:235-241.
- 8) Komp DM. The treatment of sinus histiocytosis with massive lymphadenopathy (Rosai-Dorfman disease). *Semin Diagn Pathol* 1990;7:83-86.

## Figures Legends

**Figure A:** Endoscopic image of the sigmoid colon showing numerous extramucosal nodules.

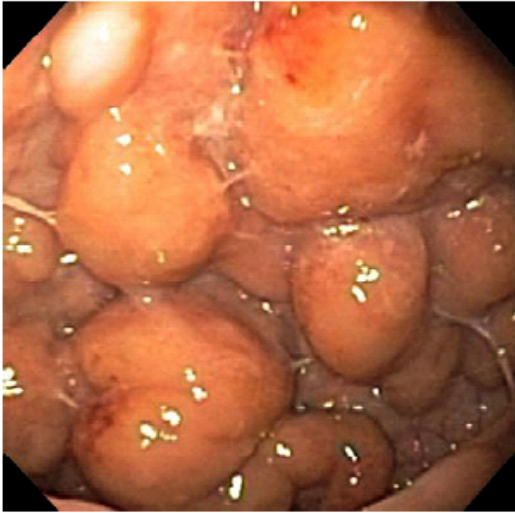

**Figure B:** Endoscopic ultrasound imaging of the sigmoid colon at 5 MHz demonstrating well-demarcated hypoechoic submucosal masses (white arrows) with intact muscularis propria (yellow arrow).



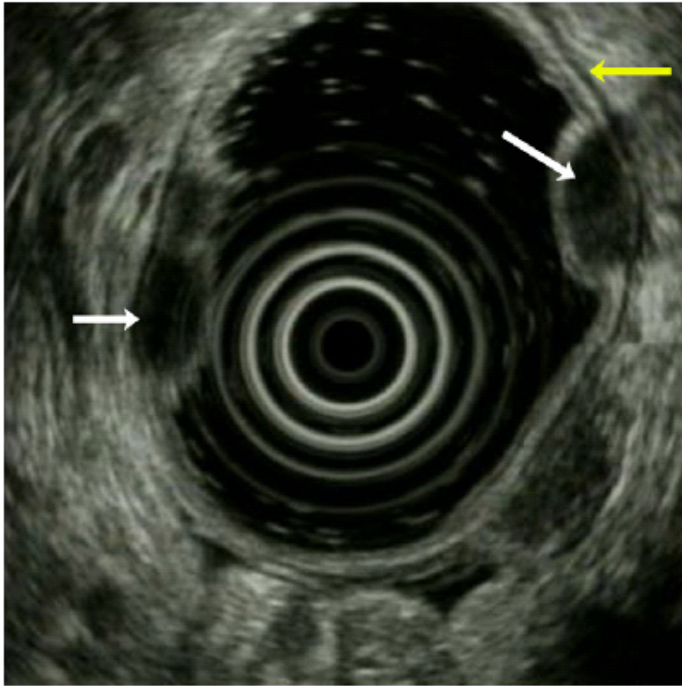

**Figure C:** Endoscopic ultrasound imaging of the sigmoid colon at 5 MHz demonstrating well-demarcated hypoechoic submucosal masses and peri-colonic lymph nodes (white arrows).



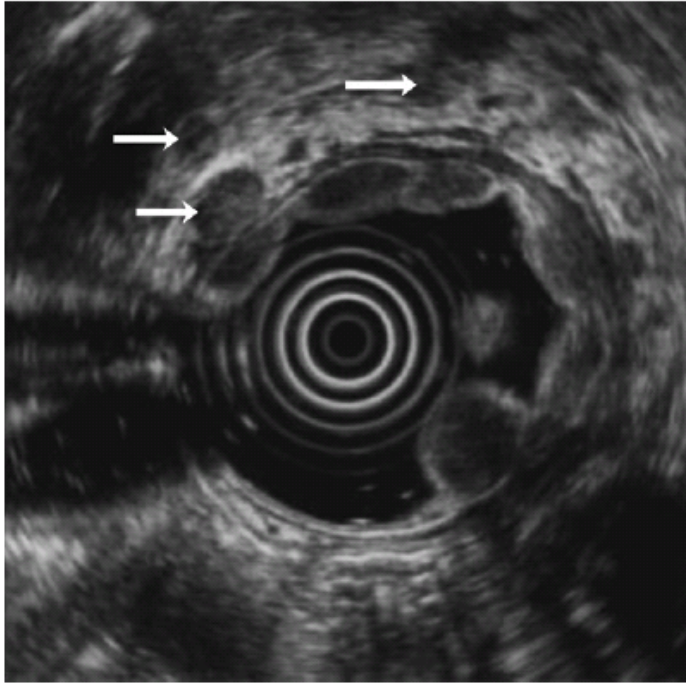

**Figure D:** Low magnification (H&E 40X original magnification) showing striking submucosal expansion (only part of which is shown here) marked by bracket. Insets, high magnification (600X original magnification) of S100 positive histiocytes with emperipolesis of neutrophil (upper, arrowed) and plasma cell (lower, arrowed).



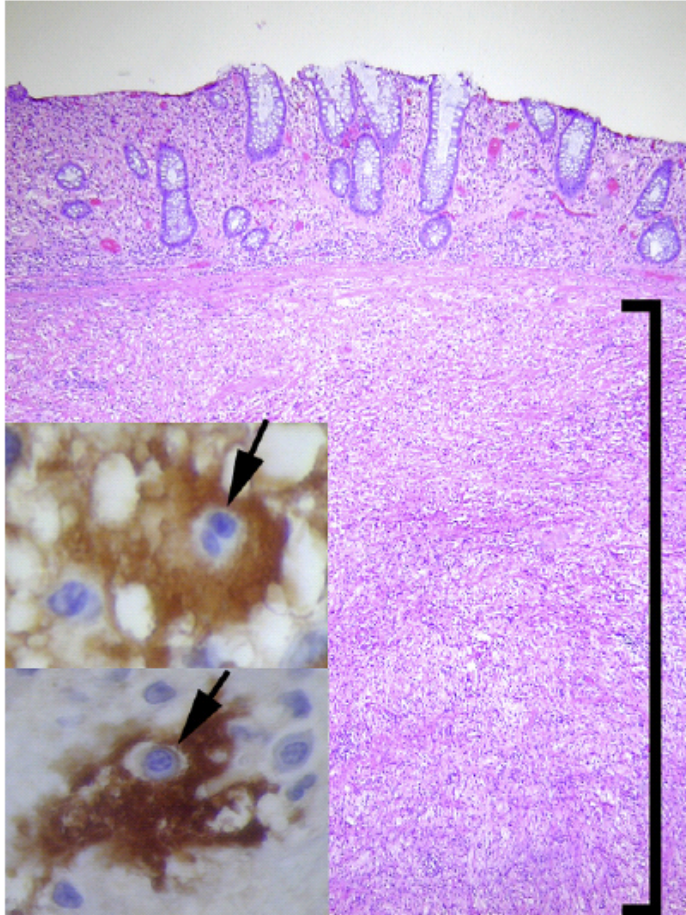

Deleted: ¶  
¶  
¶